MID LINE DEFECT OF POSTERIOR ARCH OF ATLAS IN ATLANTO-OCCIPITAL FUSION

JOLLY AGARWAL*, VIRENDRA KUMAR*, KRISHNA GOPAL*, ANURAG AGRAWAL**

Department of Anatomy, SRMS IMS, Bareilly Department of Pulmonary Medicine, SRMS IMS, Bareilly

ABSTRACT

Congenital anomalies of posterior arch of atlas are very uncommon and usually asymptomatic. The abnormalities at the craniovertebral junction are present in approximately 1% of newborn infants, but they may not produce symptoms until adult life. The following are examples of such congenital anomalies: basilar invagination, assimilation of atlas, atlantoaxial dislocation, Arnold-Chiari malformation, and separate dens of the axis. Assimilation of atlas is due to nonsegmentation at the junction of the atlas and occipital bone. During anthropometric study of 30 skulls in the Department of Anatomy and Forensic Medicine of SRMS IMS, Bareilly, one skull was discovered, which exhibited assimilation of the atlas to the occipital bone. Knowledge of atlanto-occipital fusion may be important for forensic experts, radiologists, anaesthesiologist, orthopaedic and neurosurgeons. Skeletal abnormalities at the craniocervical junction may result in sudden unexpected death. It can also result in dysphagia, dysarthria or torticollis because of compression of cranial nerves.

Keywords: Atlanto-occipital fusion, posterior arch, foramen magnum

INTRODUCTION

Congenital anomalies of the posterior arch of the atlas, though uncommon, are well documented. The abnormalities at the Craniovertebral junction are present in approximately 1% of newborn infants, but they may not produce symptoms until adult life. The following are examples of such congenital anomalies: basilar invagination, assimilation of atlas, atlantoaxial dislocation, Arnold-Chiari malformation, and separate dens. There may be partial or complete absence of the posterior arch. Clinical presentation in the patient with

posterior arch anomaly is highly variable, and may range from being asymptomatic to quadriparetic.

Craniovertebral abnormalities have been recorded for many years in morphological and clinicoradiological studies. The most probable cause of the occipitalization is a congenital disorder. The atlanto-occipital fusion may lead to narrowing of the space for medulla oblongata, spinal cord and vertebral artery. This in turn may lead to many physiological symptoms. In patients with the atlanto-occipital fusion, the clinical findings suggest that the major

Dr.Jolly Agarwal, JR-3, Department Of Anatomy, SRMS IMS, Bareilly

Email id: dranurag 1992@yahoo.co.in, Phone no.09458701446

neurological compression is due to the odontoid projection into the foramen magnum. The signs and symptoms of pyramidal tract, anterior bulbar and cranial nerve involvement may be present².

Assimilation of atlas occipitalization of atlas or atlanto-occipital fusion is one of the common skeletal abnormalities of upper cervical spine. Anomalies in the region of the foramen magnum were of interest mainly to anatomist3, the fusion of occipital bone with the first cervical vertebra result in compression of first cervical nerve and vertebral artery because first cervical nerve and vertebral artery were on the superior surface of posterior arch of atlas. It should be noted that vertebral artery is an important artery grooving the superior surface of the posterior arch of atlas and the compression of the artery may compromise blood flow to the brain. Similarly, compression of first cervical nerve may cause neurological symptoms. Neurological presentations depend on type of defect of posterior arch of atlas.

According to Currarino⁴, congenital anomalies of the posterior arch of the atlas were classified as follows

Type A- A Failure of posterior midline fusion of the two hemi-arches

Type B Unilateral cleft

Type C Bilateral cleft

Type D Absence of the posterior arch with persistent posterior tubercle

Type E Absence of the entire arch including posterior tubercle

Type A anomaly was seen over the 90% of all posterior arch defects and present in 3% to 4% of individuals. In their study, they estimated that the

Type B to E anomalies were seen in 0.69% of all population. It is important to determine the type of the defect of the posterior arch of atlas to understand the clinical significance and to prevent major neurological deficits.⁵

Standard text books of Anatomy do not high light much on the fusion of occipital bone with the first cervical vertebra; hence the research reports are the only source of information. Defect of posterior arch of atlas is believed to occur due to failure of local chondrogenesis rather than ossification.

MATERIALS & METHODS

A total of 30 skulls in the Department Of Anatomy and Department Of Forensic Medicine, SRMS IMS Bareilly were included in the study. The dried bones were studied in detail. We noted one skull showing occipitalization of atlas. Appropriate measurements were taken and the specimen was photographed.

OBSERVATION AND RESULTS

Out of 30 adult human skulls studied, we observed atlanto-occipital assimilation (Fig.1) in one skull only amounting to approximately 3.33%. The skulls were randomly selected without considering age and sex. Each skull was carefully observed for variations. The skull showed incomplete fusion of a posterior arch of atlas and occipital bone in the midline. Anterior arch was complete and anterior tubercle was present (Fig.2). The left lateral mass and left posterior arch of atlas were incompletely fused with the occipital bone while right lateral mass and right posterior arch of atlas were

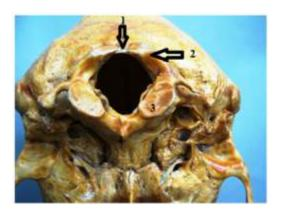

Fig.1. Inferior view of skull showing 1-posterior midline defect, 2- posterior arch of atlas, 3- inferior articular facet, 4- anterior tubercle of anterior arch of atlas

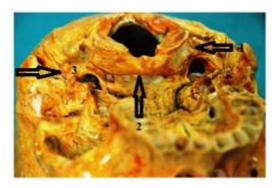

Fig. 2. Anterior view of skull showing 1-absence of anterior bar and presence of posterior bar of transverse process of atlas, 2-anterior arch of atlas is complete and incomplete fusion of anterior arch of atlas and occipital bone in the midline, 3-process projecting from occipital bone towards transverse process of atlas showing incomplete fusion

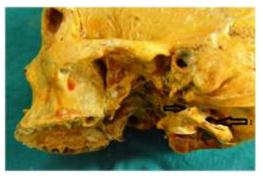

Fig. 3. Left lateral view of skull showing 1-foramen on superior surface of posterior arch of atlas, 2-left lateral mass and left posterior arch of atlas were incompletely fused with occipital bone

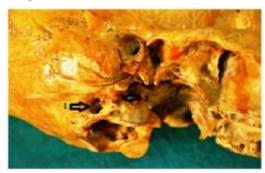

Fig. 4 Right lateral view 1-showing foramen on the superior surface of posterior arch of atlas, 2- showing complete fusion of lateral mass of atlas and posterior arch of atlas with occipital bone

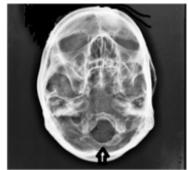

Fig.5. Photoradiograph showing posterior midline defect

completely fused with the occipital bone. The skull showed foramen on the superior surface of posterior arch of atlas on both side (Fig. 3 & 4). The skull showed midline defect in posterior arch of atlas (Fig. 5) measuring 0.5 cm because of failure of fusion of right and left halves of the posterior arch and absence of posterior tubercle (Fig.1). The left and right posterior arches extend 3 cm and 2.5 cm from the inferior articulating surface of left and right side, respectively. The superior articular facet of right side was completely fused with the occipital condyles while superior articular facet of left side was incompletely fused with the occipital condyles. The maximum transverse width of the inferior articulating surface measured 1.25 cm and 1.75 cm on left and right sides, respectively. The transverse processes of atlas were having incomplete foramen transversarium. opening anteriorly, because of absence of anterior bar; but the posterior bars were present (Fig. 2). The antero-posterior diameter and transverse diameter of foramen magnum are 3 cm, and 3 cm respectively which are within normal limit as some studies suggest^{6,7,8}. The hypoglossal canals were present on both sides.

DISCUSSION

The central regions of all four occipital sclerotomes contribute to the parachordal cartilage, which surrounds the notochord and extends as a flat plate on either side of it by the end of the seventh week, forming the basioccipital component of the occipital bone. The exoccipital components (derived from

sclerotomes 3 and 4) chondrify soon afterwards; they border the rostral half of the foramen magnum, forming the occipital arch, which is developmentally equivalent to the neural arch components of vertebrae.⁶

The embryological reasons for the occipitalization of atlas are due to failure to differentiate the fused caudal and cranial segments of the fourth occipital and first cervical sclerotomes and the lack of segmentation and separation between the loose and dense zones of the first cervical sclerotome.

In patients with the atlanto-occipital fusion, the clinical findings suggest that the major neurological compression is due to the odontoid projection into the foramen magnum. The signs and symptoms of pyramidal tract, anterior bulbar and cranial nerve involvement may be present. Spano and Darling suggest that any morphological and structural alteration of the cervical spine may lead to stenosis or substenosis of the vertebral arterial circulation and hence to brain stem anoxia.

Although atlanto-occipital fusion is a congenital condition, many patients do not develop the symptoms until the second decade of life. Lopez et al. reported that three patients with atlanto-occipital fusion have had cervical pain and two patients had tonic or clonic convulsions. Iwata et al. reported a case of atlanto-occipital fusion with unusual neurological symptoms. Sabuncuoglu H et al. reported a case of hypoplasia of the posterior arch of the C1. They said that upper cervical anomalies can be misinterpreted as fractures, luxation, osteolysis or instability. Bose A

and S Shrivastava¹² found in their study that there is partial fusion of the incomplete bony ring of the atlas to the base of occipital bone.Radhika Paramesh Mudaliar et al. 13 showed occipitalization of atlas in 2 skulls out of 200 dry adult human skulls (1%). One of the skulls showed partial fusion (0.5%) while the other showed complete occipitalization(0.5%). They concluded that knowledge of bony fusion between the cranial base and the first cervical vertebrae is important as such skeletal anomaly may result in sudden unexpected death due to compression of vital structures such as brain stem and vertebral arteries.

Shaikh V G et al. ¹⁴ found atlanto-occipital assimilation in one skull out of 82(1.21%) while we found atlanto-occipital assimilation in one skull out of 30(3.33%). Khamanarong K et al ¹⁵ detected occipitalization of the atlas in 2 skulls (0.32%) out of studied 633 skulls . The first case was a male skull (54 years of age at decease), where the atlas was partially fused to the occipital bone. The second case was also a male skull (59 years of age at decease) showing complete fusion of the anterior arch of the atlas.

Congenital defects of posterior arch of atlas are rare and most of them are found incidentally. This anomaly is thought to develop due to a failure of chondrogenesis. These defects were classified into five types, depending on the presence of posterior tubercle. In our study we found type "A" anomaly according to "Currarino classification" of congenital anomalies of the posterior arch of the atlas. Because of the neurological presentation associated with the type of the defect, it is

worthy to recognize and classify the exact type.

REFERENCES

- 1. Bergman RA, Afifi AK, Miyauchi R. Compendium of human anatomical variations. Baltimore: Urban and Schwarzenberg. 1988; 197.
- 2. Hensinger RN.Osseous anomalies of the craniovertebral junction. Spine. 1986; 11: 323-333.
- 3. Mc,Rae, D.L.; Barnon, A.S. (1953): Occipitalization of atlas. American Journal of Roentgenology 70: 23 45.
- Currarino G, Rollins N, Diehl JT. Congenital defects of the posterior arch of the atlas: a report of seven cases including an affected mother and son. Am. J. Neuroradiol. 1994; 15: 249-254.
- 5. Ozdolap S, Sarikaya S, Balbaloglu O, Kalayci M Congenital defects of posterior arch of the atlas: a case report, Neuroanatomy (2007) 6: 72–74
- 6. Singh R, Saini V, Bandopadhyay M, Tripathi S K, Shamal S N, International Journal of Anatomical Variations. 2009;2:65-68.
- Jayanthi V., Kulkarni, R. Kulkarni, R.N., Atlanto- Occipital Fusion – Report Of Two Cases, JAnat. Soc. India. 2003;52(1):71-73.
- 8. Darling P, Spano D, Cardiovascular changes in degenerative cervicopathy. Chiropractic treatment. In:Mazzarelli JP, Ed. Chiropractic Interprofessional Research. Torino, Edisoni Minerva Medica. 1982;77–88.
- Lopez ZA, Limousin LA, Mantz JR. Contribution a la sistematica de las mal formations del atlas a la luz de una neuva malformation inestable. Rev. Clin. Espanola. 1964; 94: 208–215.
- 10. Iwata A, Murata M, Nukina N,

- Kanazawa I. Foramen magnum syndrome caused by atlanto-occipital assimilation. J. Neurol. Sci. 1998; 154: 229–231.
- 11. S Hakan, O Selcuk, K Demet, T Erdener.Congenital Hypoplasia of the Posterior Arch of the Atlas: Case Report and Extensive Review of the Literature. Turkish Neurosurgery 2011, 21: 1, 97-103
- 12. Bose A and S Shrivastava. Partial occipitalization of atlas. International Journal of Anatomical Variations (2013) 6: 81–84
- 13. Mudaliar P R, , Shetty S, Nanjundaiah K, Kumar J P, Jyothi KC5. An Osteological Study of Occipitocervical Synostosis: Its Embryological and Clinical Significance. Journal of Clinical and Diagnostic Research. 2013, 7(9): 1835-

- 1837
- 14. Shaikh V G, Kulkarni P. R., Murudkar P. H. Atlanto-occipital assimilation case report with its clinico-anatomical correlations. Jour of Med Sc & Tech 2(1) 45-49.
- 15. Khamanarong K, Woraputtaporn W, Ratanasuwan S, Namking M, Chaijaroonkhanarak W, Sae-Jung S. Occipitalization of the atlas: Its incidence and clinical implications. Acta Medica Academica 2013; 42(1):41-45